

Primary alveolar rhabdomyosarcoma of breast with bone marrow metastasis mimicking acute leukemia: a diagnostic challenge

Introduction:

Rhabdomyosarcoma (RMS) is the most common soft tissue sarcoma in children. RMS of the breast is most often metastatic from another site. Here, we describe one case of primary breast alveolar rhabdomyosarcoma with bone marrow metastasis mimicking an acute myeloid leukemia.

Case Features:

•15-year-old girl presents with a rapidlyenlarging right breast mass.

•Her CBC showed wbc: 4.4, hb: 10.5, plt: 56 leukoerythroblastosis shifted (left and granulocytes, rare blasts and occasional nucleated RBC).

•The ultrasound and Mammogram showed an infiltration of right breast with 5.2 cm hypoechoic mass at the 10'clock position.

•The clinical differential diagnosis includes acute mastitis, hemorrhage/hematoma and myeloid sarcoma/AML.

•PET Scan showed diffuse bone marrow infiltrate with possible lung lesion and hot spot in the left foot.

Pathology and Ancillar Tests:

Biopsy of the breast mass (B) revealed sheets of homogenous small round blue cell infiltrate positive for CD56, CD68 and cytoplasmic WT-1 (C-E), but negative for CD34, CD117, CD45,

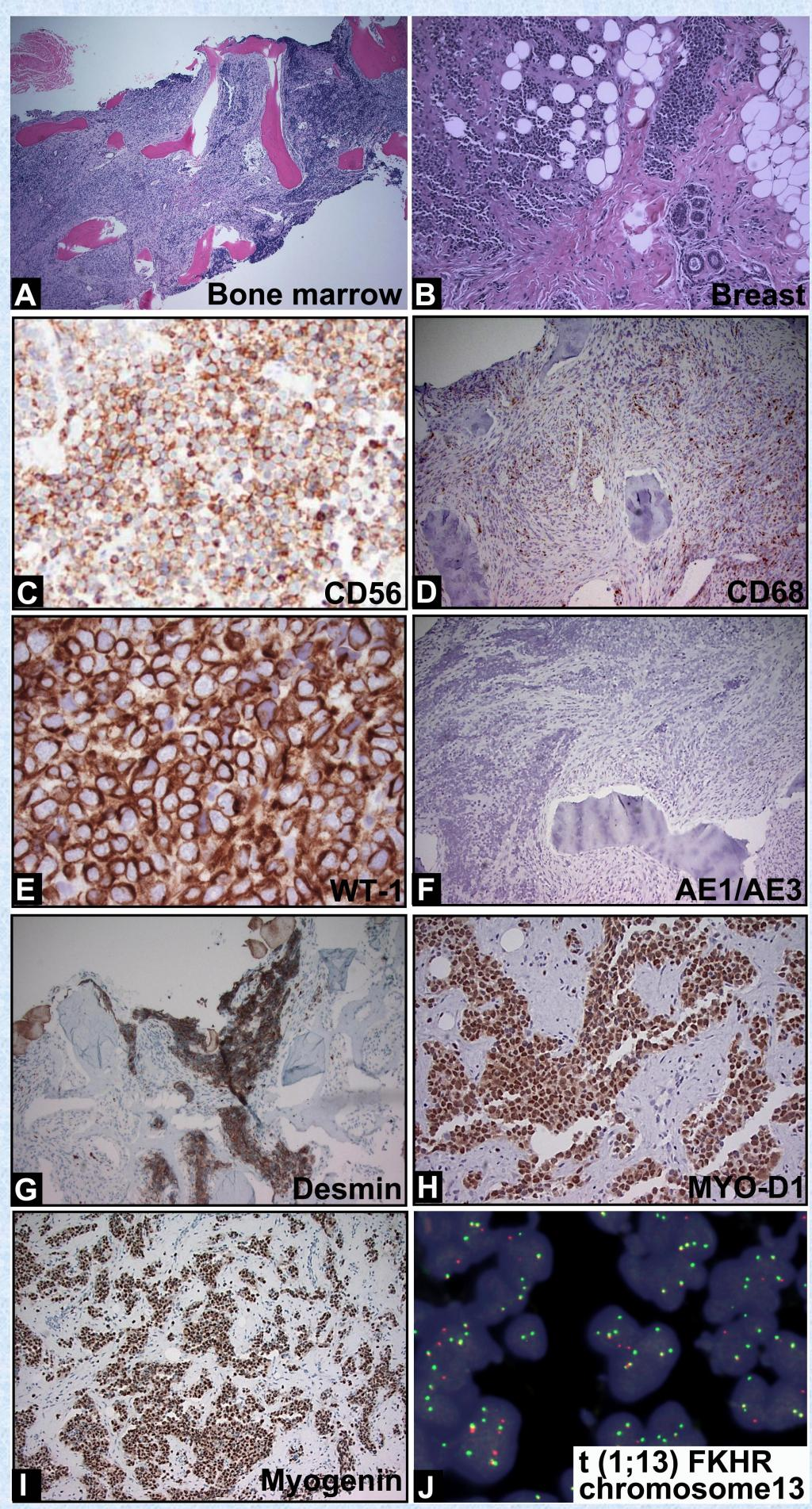

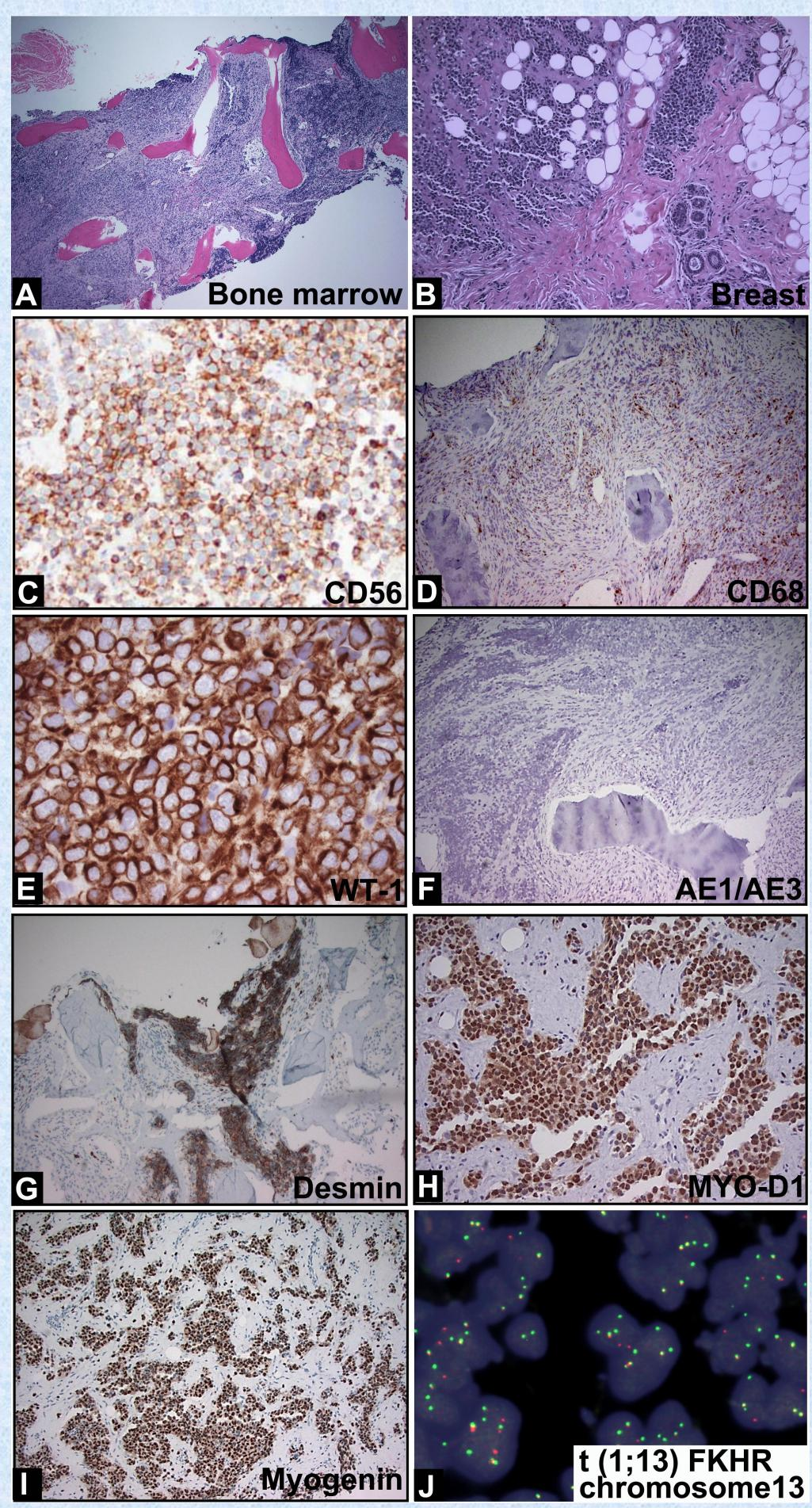

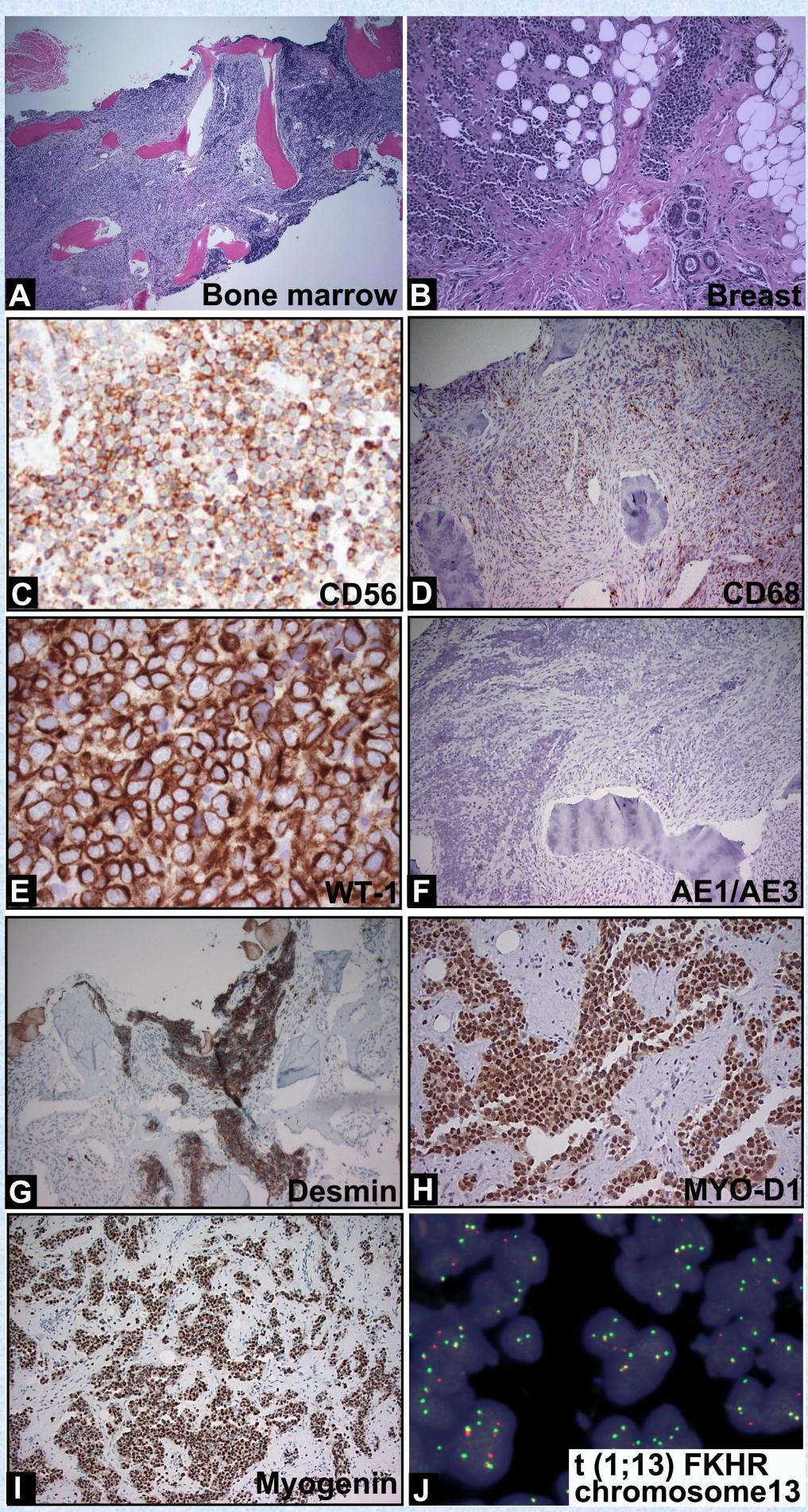

Dongguang Wei¹, Mingyi Chen¹ ¹Department of Pathology and Laboratory Medicine, University of California, Davis Medical Center, Sacramento, CA 95817

> MPO, S-100 and cytokeratin (F). The bone marrow biopsy (A) demonstrated sheets of PAS positive immature cells replacing the marrow space, and markedly diminished trilineage hematopoiesis. Therefore, an acute leukemia and possible myeloid sarcoma involving the breast was the main differential diagnosis. Further immunohistochemistry revealed cells positive for desmin, MyoD1, and myogenin (G-I).

> **Molecular Properties:** FISH study confirmed the presence of a t (1;13) translocation involving the FKHR gene on chromosome 13 in breast lesion (J).

Conclusions:

Overall, the findings are diagnostic for an alveolar RMS. Myelophthisic bone marrow metastasis, however, can mimic the clinical features of acute leukemia, which is diagnostically challenging. This case emphasizes the importance of judicious application of immunohistochemistry and molecular studies, and the expression of WT-1 and CD56 are useful markers to differentiate RMS from other small round blue cell tumors. **References**:

1. Bahrami A, Gown AM, Baird GS, Hicks MJ, Folpe AL. Aberrant expression of epithelial and neuroendocrine markers in alveolar rhabdomyosarcoma: a potentially serious diagnostic pitfall. Mod Pathol. 2008 Jul;21(7):795-806.

2. Mechtersheimer G, Staudter M, Möller P. Expression of the natural killer cell-associated antigens CD56 and CD57 in human neural and striated muscle cells and in their tumors. Cancer Res. 1991 Feb 15;51(4):1300-7.

3. Carpentieri DF, Nichols K, Chou PM, Mathews M, Pawel B, Huff D. The expression of WT1 in the differentiation of rhabdomyosarcoma from other pediatric small round blue cell tumors. Mod Pathol 2002; 15 (10): 1080-6.

